

## Anesthetic Contest in the Management of Arnold-Chiari Malformation I with Meningomyelocele: A Case Report

Dr Hari Chandra Das<sup>1</sup>, Dr Neelam Saikia<sup>2</sup>, Dr Rajib Hazarika<sup>3</sup>, Dr Rajesh Kr Barooah<sup>4</sup>, Dr Shilpi Kropi<sup>5</sup>, Prof (Dr) Mrinal Bhuyan<sup>6</sup>, Dr Angirash Bhattacharyya<sup>7</sup>

<sup>1</sup>Consultant, Department of Anaesthesia, CN Center, GMCH

<sup>2</sup>Consultant, Department of Anaesthesia, CN Center, GMCH

<sup>3</sup>Professor and HOD, Department Of Anesthesia, CN Center, GMCH

<sup>4</sup>Associate Professor, Department Of Neurosurgery, CN Center, GMCH

<sup>5</sup>Consultant, Department of Anaesthesia, Downtown Hospital, Guwahati

<sup>6</sup>Professor and HOD, Department Of Neurosurgery, CN Center, GMCH

<sup>7</sup>MCh Senior Resident, Department Of Neurosurgery, CN Center, GMCH

**Cite this paper as:** Dr Hari Chandra Das, Dr Neelam Saikia, Dr Rajib Hazarika, Dr Rajesh Kr Barooah, Dr Shilpi Kropi, Prof (Dr) Mrinal Bhuyan, Dr Angirash Bhattacharyya, (2025). Anesthetic Contest in the Management of Arnold-Chiari Malformation I with Meningomyelocele: A Case Report. *Journal of Neonatal Surgery*, 14 (21s), 111-114.

### ABSTRACT

Arnold-Chiari malformation is a very uncommon array of deformities in the posterior part of the cranium and hindbrain caused due to abnormal extension of the posterior brain into the spinal canal. Chiari malformation is further divided into subtypes 1, 2, and 3. The latter two are more common in pediatric forms and present at birth. The severity of symptoms depends upon the extent of herniation of the hindbrain due to herniation of the cerebellum through the foramen of the cranium. Also, there have been instances of absence of cerebellum. Multiple associated disorders like hydrocephalus due to increased intracranial pressure, then encephalocele, syrinx, or spinal deformity in the form of scoliosis have been presented in many cases. All these factors thus become a challenge to anesthesiologists for such patients. Hence evidence-based knowledge along with multidisciplinary, well-planned approach is required for its management

**Keyword:** scoliosis, video laryngoscopy, difficult laryngoscopy, hindbrain, malformation, chiari

### 1. INTRODUCTION

The Arnold-Chiari malformation is characterized by herniation of the cerebellum, pons, and medulla oblongata leading to multiple symptoms, including intracranial and extracranial defects [1,2]. The etiology of the malformation is not exactly known, but varied theories have been proposed, including molecular, hydrodynamic, and mechanical mechanisms [3]. A smaller cranium leading to reduce volume causes downward displacement of the cerebellar tonsils out of the cranium through the foramen magnum in type I malformation. All these can be attributed to primary congenital hypoplasia or acquired morphological abnormalities like early closure of sutures or dysplasia, which has been seen in populations with chromosome 1 and 22 mutations leading to hereditary posterior fossa hypoplasia [4]. The cause of signs and symptoms is said to be due to direct compression of surrounding neural structures, including the spinal cord, and cerebrospinal flow obstruction leading to syrinx formation, which further causes pressure symptoms on the expansion of the cavity. Another factor attributing to the condition is the underdeveloped abnormal bone, leading to the prediction of space and herniation [3]. The patients usually present with headaches and neck pain, which increases when performing the Valsalva manoeuvre. Patients also present with ocular symptoms, hearing loss, vertigo, ataxia, sleep apnoea, and fatigue. The severe stage of the disease also shows myelopathy leading to difficulty in deglutition and loss of pain and temperature in some patients. Major diagnostic tools for evaluation include magnetic resonance imaging (MRI) and routine blood investigations. The mainstay of treatment is surgery, where posterior fossa decompression is done, and a shunt is placed to drain the syrinx [4].

### Case study

A 7-year-old male of 27 kg weight came to CN Center, Gauhati Medical College and Hospital with Progressive swelling over the head and difficulty swallowing and speaking since birth. The patient complained of difficulty swallowing more solids than liquids and speaking. The Swelling over the head had a circumference of 48cm.

Further investigations revealed Obstructive Hydrocephalus and the child was planned for Right Medium Pressure Ventriculoperitoneal Shunt after clearing Pre-Anaesthetic Checkup.



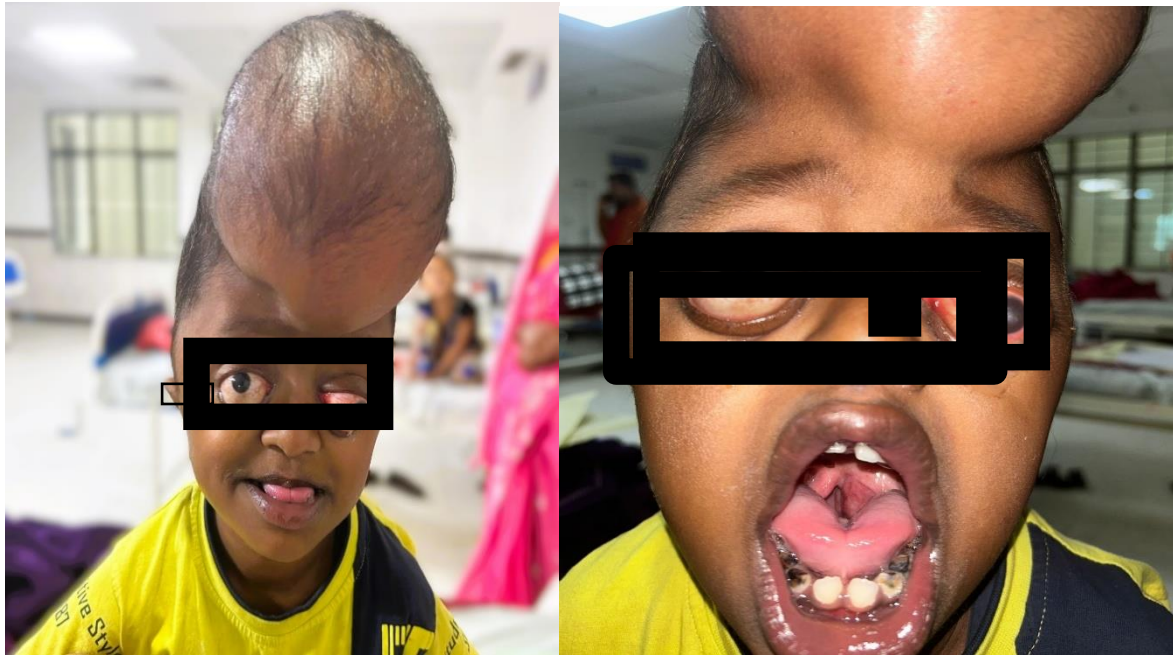

**Fig 1: Patient with difficult Airway**

In the preoperative period, nil by mouth (NBM) was confirmed, informed written consent for anaesthesia was taken and he was shifted to the operating room. Monitors were attached and vitals were noted. Two cannula 22G were secured, and preoxygenation was done with 100% oxygen. Premedication with Glycopyrolate (5mcg/kg), fentanyl (1 mcg/kg) IV, Inj Ondansetron (0.1 mg/kg), induction agent Inj Propofol (2 mg/kg) IV, and Inj Atracurium (0.1 mg/kg) were given. Direct Laryngoscopy was done and the patient was intubated with a size 5 Flexo metallic tube and proper placement was confirmed by auscultation and ETCO<sub>2</sub>. The tube was fitted at 14 cm from the lips. The patient was kept on ventilation mode with volume control mode, and tidal volume was set at 8mL/kg, respiratory rate at 18 breaths per minute, and FiO<sub>2</sub> at 50%.

Bispectral index (BIS) monitor electrodes were connected. The patient was put into a supine position and proper positioning was checked. Anaesthesia was maintained with O<sub>2</sub> and air and Sevoflurane. A fentanyl bolus dose of 1 mcg/kg was given every hour. Strict BP monitoring was done. IV fluid was replaced according to requirement. Around 200 mL of urine output were observed. The total duration of the surgical procedure was 30min. After completion of the surgical closure, propofol infusion was stopped. After the patient had signs of spontaneous breathing, thorough oral suctioning was done. The inhalational agent was stopped, and muscle relaxation was reversed with Neostigmine (0.5 mg/kg) with glycopyrrolate (0.1 mg/kg). After the patient had spontaneous eye opening and followed commands, the balloon cuff of the endotracheal tube was deflated, and the patient was extubated. The patient was shifted to ICU and kept on oxygen support for observation.



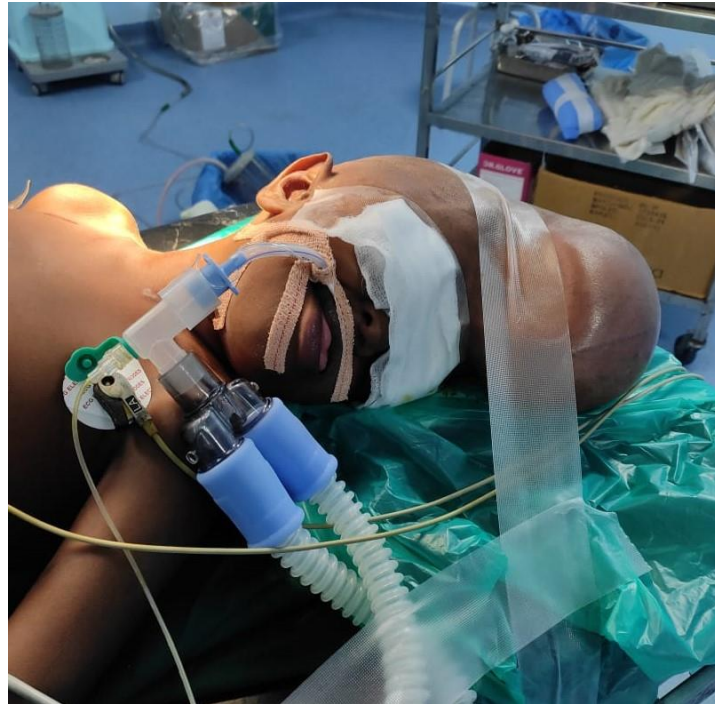

**Fig 2: Patient after Intubation**



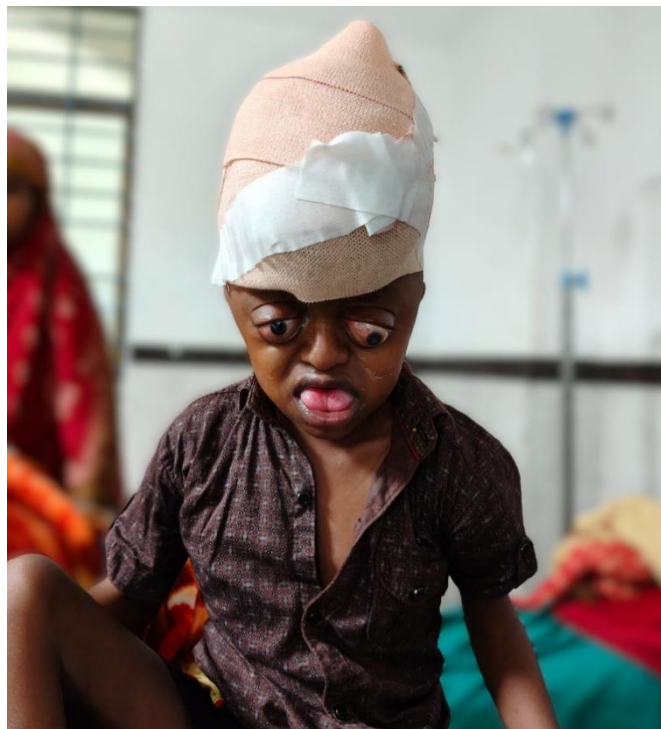

**Fig 3: Patient on Post Operative Day 2**

## **2. DISCUSSION**

The Arnold-Chiari malformation (ACM) type I comes with an array of challenges for the anaesthesiologist including (1) skeletal deformity at the craniovertebral junction, (2) autonomic dysfunction, (3) abnormal response to neuromuscular blocking agents, and (4) increased intracranial pressure. The goal of anaesthesia management for such patients has to be intensely addressing all aspects of the syndrome. In our case, we took thorough history and examination as the first step for anticipating challenges witnessed during the perioperative period. We looked for anatomical abnormalities and also assessed

the respiratory, cardiovascular, and neurological functions of the patient. As autonomic dysfunction is well recognized in patients with ACM I, which can result in hemodynamic instability, hypotension, hypoxia, and hypercarbia in the intraoperative and postoperative period [5]. We prepared radial artery cannulation for invasive blood pressure monitoring, and arterial blood gas analysis, for correction. Also, a warming blanket was put for temperature regulation. ACM I patients present with skeletal abnormalities such as atlanto-axial or atlanto-occipital fission and scoliosis, which causes difficulty in intubation; similarly our patient also had scoliosis and limitation of neck extension for which patient required video laryngoscope-assisted intubation. BIS monitoring was also placed for the measurement of sensitivity to neuromuscular blocking agents with train of four assessment and depth of anaesthesia and to prevent overdosing on muscle relaxants. Another concern in our patient was raised intracranial pressure, which could increase due to multiple reasons, including laryngoscopy response, positioning, inadequate analgesia, and drugs used during anaesthesia, hence proper consideration was done to overcome all the risk factors. Drugs such as ketamine were avoided for the same reason, also, emphasis was given to neuroprotective agents such as thiopentone for induction, and inhalational agents such as sevoflurane were preferred. Also, normocapnia was maintained throughout the surgery to avoid any rise in intracranial pressure, and peak airway pressure was maintained at 25 mmHg. The reversal of neuromuscular blockade and activation was done cautiously after assuring the return of spontaneous respiratory function and the presence of airway protective reflexes. Sometimes patients of ACM I show absence of adequate breathing efforts or airway reflexes, the extubation in such patients should be delayed and weaning should be advised. In the postoperative period, patients can present with cardiac or respiratory failure because of autonomic dysfunction, hence our patient was kept in neurological intensive care unit for strict monitoring for at least 48 h postoperatively [6].

### 3. CONCLUSION

The anaesthetic management of patients with ACM undergoing surgical management is complex and requires preparedness and careful attention to avoid complications leading to morbidity and mortality. The key message of the study is that ACM I along with its complications, such as difficult airway, increased intracranial pressure, and autonomic dysfunction, makes it very challenging and requires well-structured and disciplined management by combined anaesthesiology, neurology, and neurosurgery approach which emphasize on preoperative, intraoperative, and postoperative complications and its timely management

### REFERENCES

- [1] Bhimani AD, Esfahani DR, Denyer S, et al.: Adult Chiari I malformations: an analysis of surgical risk factors and complications using an international database. *World Neurosurg.* 2018, 115:490-500. 10.1016/j.wneu.2018.04.077
- [2] de Arruda JA, Figueiredo E, Monteiro JL, Barbosa LM, Rodrigues C, Vasconcelos B: Orofacial clinical features in Arnold Chiari type I malformation: a case series. *J Clin Exp Dent.* 2018, 10:378-82. 10.4317/jced.54419
- [3] Giammattei L, Borsotti F, Parker F, Messerer M: Chiari I malformation: surgical technique, indications and limits. *Acta Neurochir (Wien).* 2018, 160:213-7. 10.1007/s00701-017-3380-0
- [4] Markunas CA, Enterline DS, Dunlap K, et al.: Genetic evaluation and application of posterior cranial fossa traits as endophenotypes for Chiari type I malformation. *Ann Hum Genet.* 2014, 78:1-12. 10.1111/ahg.12041
- [5] Riveira C, Pascual J: Is Chiari type I malformation a reason for chronic daily headache . *Curr Pain Headache Rep.* 2007, 11:53-5. 10.1007/s11916-007-0022-x
- [6] Williams DL, Umedaly H, Martin IL, Boulton A: Chiari type I malformation and postoperative respiratory failure. *Can J Anaesth.* 2000, 47:1220-3. 10.1007/BF03019872.

..